PEDAGOGIK®

L'oreillette droite



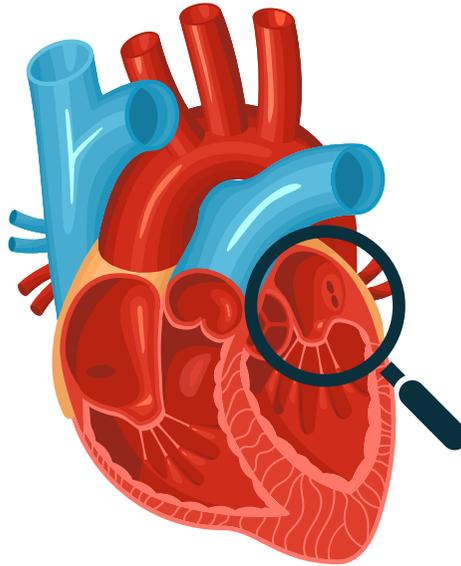

PEDAGOGIK®

L'oreillette gauche



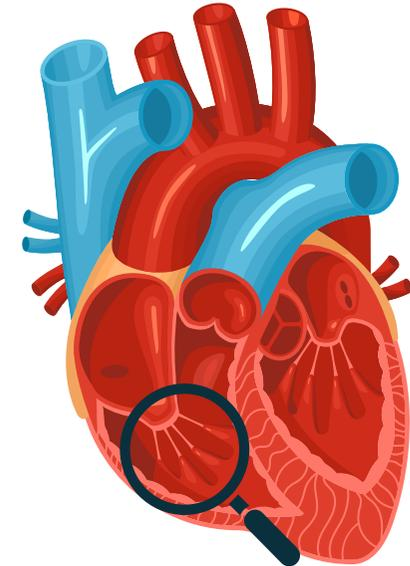

PEDAGOGIK®

La valve tricuspide



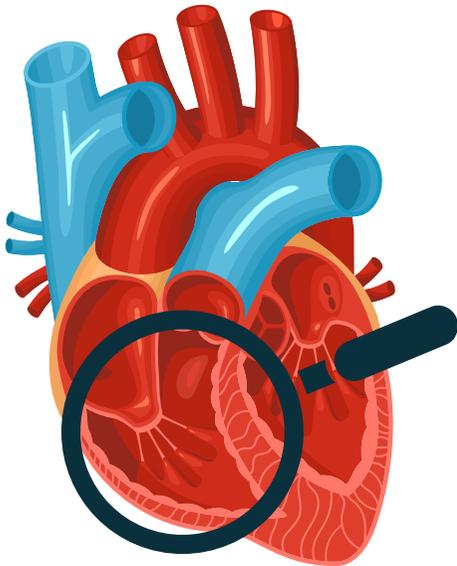

PEDAGOGIK®

Le ventricule droit



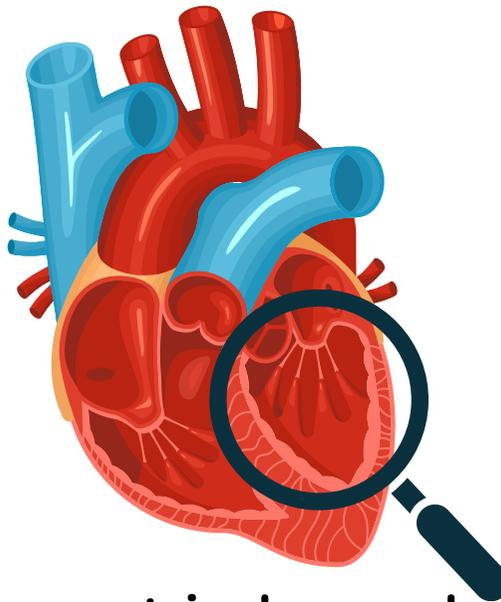

PEDAGOGIK®

Le ventricule gauche



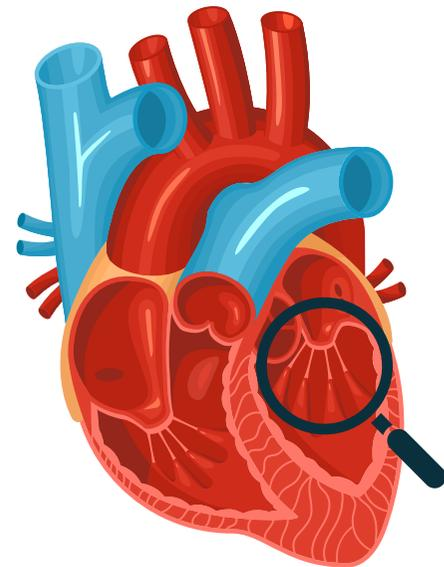

PEDAGOGIK®

La valve mitrale



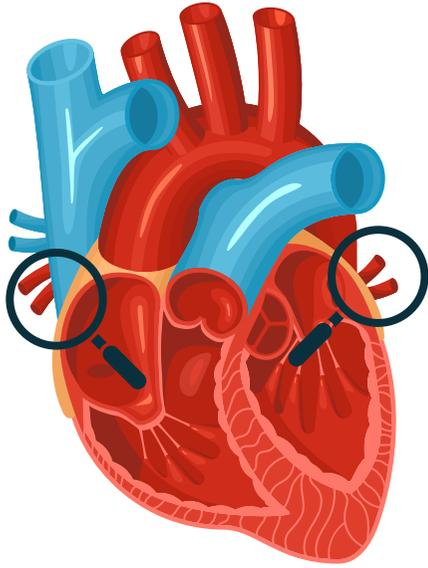

PEDAGOGIK®

Les veines pulmonaires



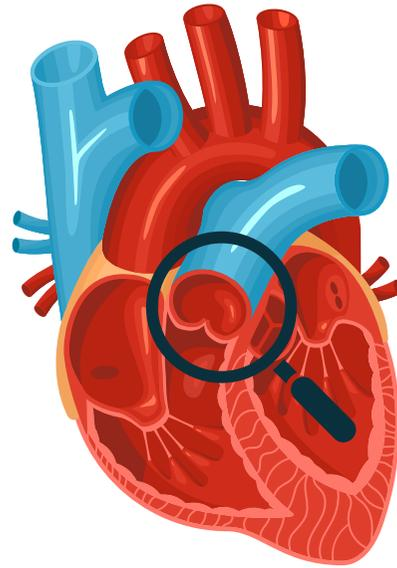

PEDAGOGIK®

La valve pulmonaire



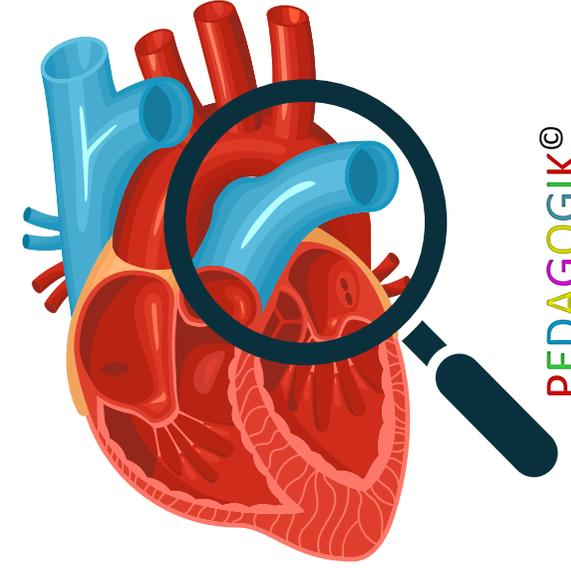

PEDAGOGIK®

L'artère pulmonaire



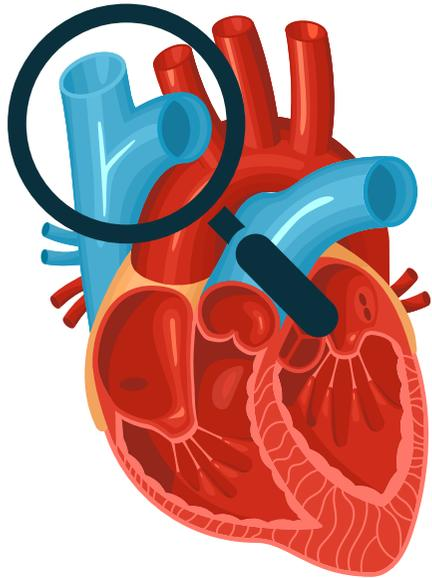

PEDAGOGIK®

La veine cave supérieure



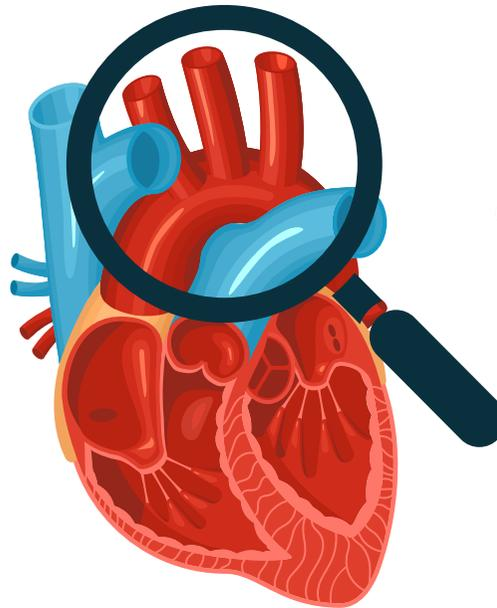

PEDAGOGIK®

L'aorte



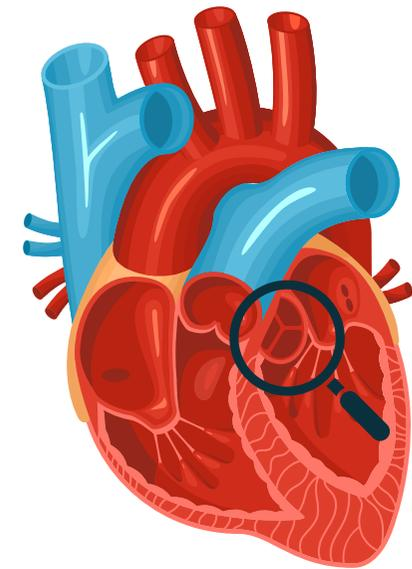

PEDAGOGIK®

La valve aortique